Lateral lingual sulcus



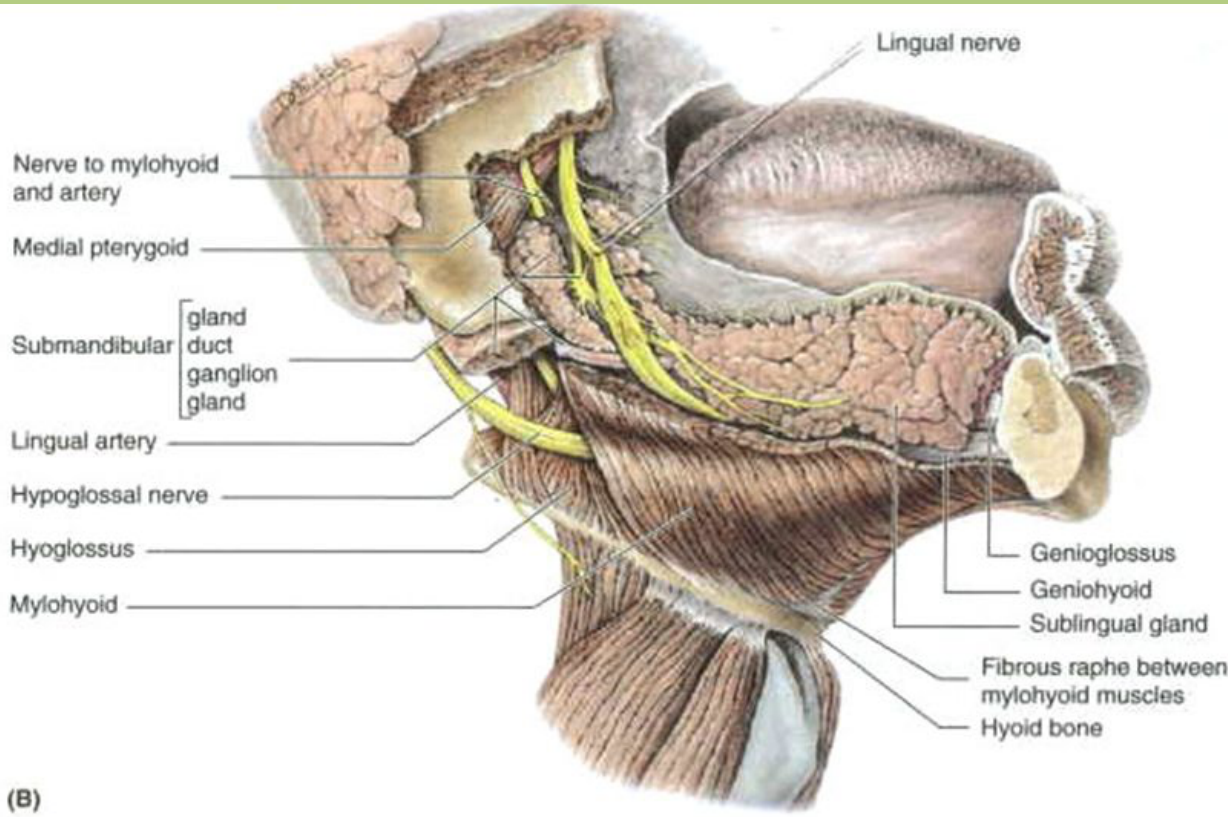

- V-shaped groove
- medial wall: hyoglossus
- lateral wall: mylohyoid
- contents from superior to inferior: lingual nerve, submandibular duct, hypoglossal nerve